



International Journal of Current Research Vol. 7, Issue, 11, pp.22560-22562, November, 2015

CASE STUDY

A RARE CASE OF SCHWANOMMA OF PALATE

*Dr. Nilam U. Sathe, Dr. Hetal Marfatia, Dr. Ratnapriya and Dr. Keya shah

Department of ENT and Head-Neck Surgery, Seth G. S. Medical College and KEM Hospital, Parel, Mumbai-400 012

ARTICLE INFO

Article History:

Received 27th August, 2015 Received in revised form 28th September, 2015 Accepted 12th October, 2015 Published online 30th November, 2015

Key words:

Palate, Schwanomma.

ABSTRACT

Introduction: Schwanomma are benign tumours of neural crest origin which are slow growing, well encapsulated soft tissue or intrabony mass. It may originate from any of central, peripheral or autonomic nerves that have Schwann cells. Two types are distinguished, central or peripheral. Schwanomma is most commonly found in tongue followed by floor of mouth, palate, gingiva, vestibule and salivary glands. We present a rare case of palatal schwanomma in a young male.

Case report: We present a case of 25 year old male patient who presented with history swelling in the roof of the oral cavity since two months. The tumour was solitary with a smooth surface. A fine needle aspiration study was indeterminate. Histopathological study revealed palatal schwanomma.

Conclusion: Palatal schwanomma is a rare benign solitary tumour. We are presenting this case since it is a rare case and patient recovered without morbidity. A high index of suspicion is required and possibility of schwanomma should be considered while observing an intraoral swelling. CT scan and fine needle aspiration plays a role in diagnosis of schwannoma. Surgical excision of the lesion was carried out. The definitive diagnosis is confirmed by the histopathological examination

Copyright © 2015 Nilam U. Sathe et al. This is an open access article distributed under the Creative Commons Attribution License, which permits unrestricted use, distribution, and reproduction in any medium, provided the original work is properly cited.

Citation: Nilam U. Sathe, Hetal Marfatia, Ratnapriya and Keya shah, 2015. "A rare case of Schwanomma of palate", *International Journal of Current Research*, 7, (11), 22560-22562.

INTRODUCTION

Schwanomma (neurilemoma, neuroma or Schwann cell tumour) (Artzi et al., 1991) are benign tumours of neural crest origin which are slow growing, well encapsulated soft tissue or intrabony mass. (Martins et al., 2009; Zachariades et al., 2001) It may originate from any of central, peripheral or autonomic nerves that have Schwann cells. (Lollar et al., 2010) It is usually found in relation to the nerve sheath but extrinsic to the nerve fascicles. The tumour is solitary with a smooth surface and slow and asymptomatic growth and the clinical features depend on the nerve of origin. It does not recur and malignant transformation is rare. Two types are distinguished, central or peripheral schwanomma. It can develop at any age, more commonly in the third and fourth decade; there is no predilection for sex. About 25-45% of schwanommas arise in head and neck region with just 1% in the oral cavity, where it is most commonly found in tongue followed by floor of mouth, palate, gingiva, vestibule and salivary glands. (Isildak et al., 2010; Baranovic et al., 2006; Pfeifle et al., 2001; Baliga et al., 2009) Clinically these resemble salivary gland tumour, fibroma, lymphoma, palatal abscess.

*Corresponding author: Dr. Nilam U. Sathe, Department of ENT and Head-Neck Surgery, Seth G. S. Medical College and KEM Hospital, Parel, Mumbai-400 012 (Martins et al., 2009; Zachariades et al., 2001; Pfeifle et al., 2001; Baliga et al., 2009) In the following case we present a rare case of palatal schwanomma in a young male.

Case Report

Here we present a case of 25 year old male patient who visited the department of ENT at KEM hospital with history swelling in the roof of the oral cavity since two months. He had only mild discomfort while swallowing and no other significant complaint. It was not associated with pain or sudden increase in size. On clinical examination there was a 2 X 2X 1.5 cm mass seen just anterior to the of hard and soft palate, more on the right side (Fig. 1). It was pink, smooth, mobile, and firm in consistency with regular margins, non - tender and the overlying mucosa was normal. There was no involvement of surrounding dentition, floor of nasal cavity or septum and no associated cervical lymphadenopathy. Computerised tomography scan revealed a soft tissue mass 12mm x 20mm, present on right side of hard palate posteroaterally with provisional diagnosis as minor salivary gland tumor and it eliminated the possibility of any periapical mass or impacted third maxillary molar. Possibility of benign salivary gland tumour and benign mesenchymal lesions were considered in the differential diagnosis. A fine needle aspiration study was performed but was indeterminate. A wide local excision was

performed. The specimen grossly was yellowish and encapsulated. (Fig.2) Histopathological study revealed presence of spindle shaped cells with palisade arrangement surrounding a central necrotic area.

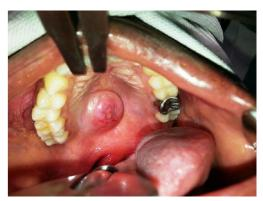

Fig. 1. Clinical photograph of patient showing right sided palatal swelling (Schwannoma)

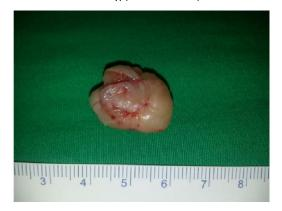

Fig. 2. Photograph showing excision of Schwannoma

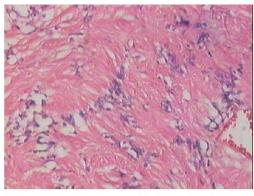

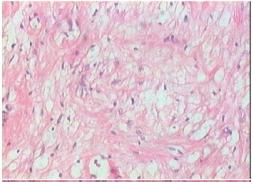

Fig. 3 (a&b). Histopathological examination typically of Schwannoma (Antoni type A & type B tissue)

Histologically, it exhibits two main patterns – Antoni A and Antoni B. Antony a tissue is represented by verocay bodies. There is palisading of the nuclei about a central mass of cytoplasm. In contrast Antoni B tissue is a loosely arranged stroma in which the fibers and cells from no distinctive pattern. A mixed picture of both types can exist. The final diagnosis was schwanomma (Fig. 3 a and B). Post operative period was uneventful.

DISCUSSION

Schwanomma or neurilemoma is a solitary, encapsulated, slow growing benign tumour arising from Schwann cells of peripheral nerve sheath. (López-Carriches et al., 2009; Rahpeyma et al., 2012; Prasanna Kumar and Meghashri, 2012; Shetty et al., 2012) Most commonly present in the head and neck, less frequently in the oral cavity, palatal schwanomma being a rare location. (López-Carriches et al., 2009) First case report of schwanomma in the hard palate was by Jones in 1987 and as of now 16 cases of palatal schwanomma has been reported, amongst which females have been more commonly affected compared to males. (Hribernik et al., 1992) Various studies differ in gender predilection. In a study by Lucas et al females are more frequently involved compared to males, where as William et al reported greater male predilection and a study by Weiss showed equal tendency in both males and females. (Martins et al., 2009; Isildak et al., 2010)

There are of two types, most common being the encapsulated one where it is surrounded by dense fibrous connective tissue and the other one is pedunculated, similar to a fibroma. (DasGupta et al., 1969) Diagnosing the tumour preoperatively is a challenge as fine needle aspiration cytology most if the times is indeterminate. (Hribernik et al., 1992; Kun et al., 1993; Colreavy et al., 2000) But computerised tomography and magnetic resonance imaging may be if help where it looks like a well defined tumour and the associated cystic changes may be present on account of haemorrhage or necrosis or mucinous degeneration within the tumour. (Ku and Yeh, 2000) The differential diagnosis includes benign salivary gland tumour most common being pleomorphic adenoma, malignant salivary gland tumour like mucoepidermoid carcinoma and other tumours of mesenchymal origin. (Muniz Santana et al., 2008)

Das Gupta et al. (1969) reported on 136 cases of schwannoma in the head and neck that consisted of 60 cases in the neck, 10 cases in the parotid gland, 9 cases in the cheek, 8 cases in the tongue, and 8 cases in the pharynx. Kun et al. (1993) reported in their study 49 cases, 18 cases in the neck, 11 cases were in the tongue. Wakoh et al. (2005) reported 22 cases of schwannomas among these, tumours located in palate 7 cases, tongue 4 cases, submandibular region or oral floor 3, buccal mucosa 2, mental skin 2, lip 2, gingival 1, temporal region 1.

The histological appearance consists of two types of tissues, Antoni A and Antoni B. Antoni A represents spindle cells organised in pallisaded sworls surrounding a central acellular eosinophilic zone called as verocay bodies. Antoni B comprises of spindle cells haphazardly distributed in light fibrillar matrix. (Artzi et al., 1991; Martins et al., 2009; Zachariades et al., 2001; Lollar et al., 2010; Isildak et al., 2010; Baranovic

et al., 2006; Pfeifle et al., 2001; Baliga et al., 2009; López-Carriches et al., 2009; Rahpeyma et al., 2012; Prasanna Kumar and Meghashri, 2012; Shetty et al., 2012; Hribernik et al., 1992; Kun et al., 1993; Colreavy et al., 2000; Ku et al., Yeh et al., 2000; Muniz Santana et al., 2008; DasGupta et al., 1969; Kun et al., 1993; Wakoh et al., 2005) Treatment of choice is surgical excision. Malignant transformation being rare. (Dicerbo et al., 1992)

Conclusion

Palatal schwanomma is a rare benign solitary tumour. A high index of suspicion is required and possibility of schwanomma should be considered while observing an intraoral swelling. CT scan and fine needle aspiration plays a role in diagnosis of schwannoma. The definitive diagnosis is confirmed by the histopathological examination. It is possible to do the complete surgical excision of Schwannoma with complete cure and without complication.

REFERENCES

- Artzi Z, Taicher S, Nass D. Neurilemmoma of the mental nerve. *J Oral Maxillofac Surg.*, 1991; 49:196-200
- Baliga M, Uppal N, Ramanathan A. Schwannomas of the head and neck: a case series. *J Maxillofac Oral Surg.*, 2009; 8(3):283-6
- Baranovic M, Macan D, Begovic EA, Luksic I, Brajdic D, Manojlovic S. Schwannoma with secondary erosion of mandible: case report with a review of the literature. Dentomaxillofac Radiol., 2006; 35:456-60.
- Colreavy MP, Lacy PD, Hughes J, Bouchier-Hayes D, Brennan P, O'Dwyer AJ, *et al.* Head and neck schwannomas--a 10 year review. *J Laryngol Otol.*, 2000; 114:119-24
- DasGuptaTK, Brasfield RD, Strong EW, Hadju IS. Benign Solitary Schwannomas (neurilemmomas). *Cancer*, 1969; 24:355-66.
- Dicerbo M, Sciubba JJ, Sordill WC, Deluke MD. Malignant schwannoma of the palate: A case report and review of the literature. *J Oral Maxillofac Surg.*, 1992; 50:1217-21.
- Hribernik SJ, Gould AR, Alpert B, Jones JL. Well-circumscribed mass of the lateral floor of the mouth. *J Oral Maxillofac Surg.*, 1992; 50:741-6
- Isildak H, Yilmaz M, Ibrahimov M, Aslan M, Karaman E, Enver O. Schwannoma of the hard palate. *J Craniofac Surg.*, 2010; 21(1):276-8.

- Ku HC, Yeh CW. Cervical schwannoma: a case report and eight years review. *J Laryngol Otol.*, 2000; 114:414-7
- Kun Z, Qi DY, Zhang KH. A comparision between the clinical behavior of the neurilemomas in the head and neck and oral and maxillofacial region. *J Oral Maxillofac Surg.*, 1993; 51:769-71.
- Kun Z, Qi DY, Zhang KH. A comparison between the clinical behavior of neurilemmomas in the neck and oral and maxillofacial region. J Oral Maxillofac Surg., 1993; 51:769-71.
- Lollar WK, Pollak N, Liess DB, Miick R, Zitsch R. Schwannoma of the hard palate. *Am J Otolaryngol.*, 2010; 31(2):139-40.
- López-Carriches C, Baca-Pérez-Bryan R, Montalvo-Montero S. Schwannoma located in the palate: Clinical case and literature review. *Med Oral Patol Oral Cir Bucal.*, 2009; 14:465-8.
- Martins DM, Jesus LA, Fernandez SPK, Bussadori KS, Taghloubi AS, Martins M. Intraoral schwannoma: Case report and literature review. *Indian J Dent Res.*, 2009; 20(1):121-5.
- Muniz Santana MV, Barroso Duarte EC, Batista Rodrigues Johann AC, de Fátima Correia-Silva J, Ferreira de Aguiar MC, Alves Mesquita R. Ulcerated midline nodule of the hard palate. *Oral Surg Oral Med Oral Pathol Oral Radiol Endod.*, 2008; 105:412-6.
- Murthy VA, Ramasamy S, Sunitha M. Schwannoma of the hard palate. *Indian J Otolaryngol Head Neck Surg.*, 2010; 61(1):52-4.
- Pfeifle R, Baur DA, Paulino A, Helman J. Schwannoma of the tongue: Report of 2 cases. *J Oral Maxillofac Surg.*, 2001; 59:802-4.
- Prasanna Kumar D, Meghashri K. Schwannoma of the hard palate: a case report and review of literature. *J Adv Oral Research*, 2012; 3:24-9.
- Rahpeyma A, Jafarian AH, Khaje Ahmadi S, Sarabadani J. A schwannoma of the soft palate in a child: Histological and immunehistochemical features and surgical method. *Iran J Otorhinolaryngol.*, 2012; 24:95-9
- Shetty SR, Mishra C, Shetty P, Kaur A, Babu S. Palatal schwannoma in an elderly woman. *Gerodontology*., 2012; 29:1133-5.
- Wakoh M, Yonezu H, Otonari T, Sano T, Matsuzaka K, Inoue T *et al.* Two cases of schwannoma with marked cystic changes. *Dentomaxillofac Radiol.*, 2005; 34:44-50.
- Zachariades N, Skoura C, Papageorgiou G, Chrissomali E. Giant ancient neurilemmoma of the cervical region: Report of case. *J Oral Maxillofac Surg.*, 2001; 59:668-72. 4.
