

Available online at http://www.journalcra.com

International Journal of Current Research Vol. 9, Issue, 12, pp.62442-62444, December, 2017 INTERNATIONAL JOURNAL OF CURRENT RESEARCH

# **CASE REPORT**

# ACUTE SEVERE PANCREATITIS WITH MULTI-ORGAN FAILURE ASSOCIATED WITH FAMILIAR HYPERTRIGLYCERIDEMIA IN A RURAL YOUNG –A VERY RARE CASE REPORT

## \*Dr. K. C. Das, Dr. Saroja, S. and Dr. Seema Mishra

Department of Gastroenterology and Hepatology, Apollo Hospital, Bhubaneswar, Odisha

Hypertriglyceridemia is a rare cause of Acute pancreatitis up to 10% cases. In treatment, pancreatic

rest, lifestyle changes, medications (fibrates, n-3 polyunsaturated fatty acids, and nicotinic acid) are

essential. Many experimental treatment modalities have been reported as insulin and heparin infusion

and plasmapheresis. In this study we present the hypertriglyceridemia-induced acute severe

pancreatitis with multi-organ dysfunction which had not been reported in the past.

**ARTICLE INFO** 

### ABSTRACT

Article History: Received 20<sup>th</sup> September, 2017 Received in revised form 12<sup>th</sup> October, 2017 Accepted 08<sup>th</sup> November, 2017 Published online 27<sup>th</sup> December, 2017

#### Key words:

Hypertriglyceridemia, Acute severe pancreatitis and MODS.

*Copyright©2017, Dr. Das et al.* This is an open access article distributed under the Creative Commons Attribution License, which permits unrestricted use, distribution, and reproduction in any medium, provided the original work is properly cited.

**Citation: Dr. K. C. Das, Dr. Saroja, S. and Dr. Seema Mishra. 2017.** "Acute severe pancreatitis with multi-organ failure associated with familiar hypertriglyceridemia in a rural young –A Very rare case report", *International Journal of Current Research*, 9, (12), 62442-62444.

## **INTRODUCTION**

Hypertriglyceridemia-induced pancreatitis (HTIP) is a rare but well known clinical condition after alcohol and gall stone disease. Triglyceride (TG) level above 1000 mg/dL is defined as chylomicronemia and chylomicronemia syndrome (CS) is the condition being one of eruptive xantomas, lipemia retinalis, or abdominal pain/pancreatitis (Leaf, 2008). The exact mechanism of hypertriglyceridemia (HTG) in pancreatitis could not be identified clearly (Sandhu *et al.*, 2011) and many treatment modalities were reported. In this study, we reported an extremely high levels of triglyceride with severe form of acute pancreatitis with multi-organ dysfunction and demise.

### **Case Presentation**

A 26-year-old man was admitted to emergency department with two days history of abdominal pain, nausea, and nonbilious vomiting. He had no past medical history of diabetes mellitus, hypertension, hypothyroidism or hypertriglyceridemia. The patient denied any fever, jaundice, or alcohol consumption. His family history has strong evidence of dyslipedimia. The physical examination showed a temperature of 40.8°C, blood pressure of 90/60 mmHg, respiratory rate of 43/min, and pulse rate of 123/min.

The abdomen examination was significant for rebound tenderness in epigastric region with a mass. Patient was conscious but drowsy. Relevant laboratory results at the time of admission were as follows. White blood cell count was 17.740/mm<sup>3</sup> (ref: 3.2–9.7), hemoglobin was 17.5 g/dL (ref: 13– 17.2), and C-reactive protein was 32.4 mg/dL (ref: 0-5). Blood glucose level was 417 mg/dL (ref: 74-106), urine ketones were (+) and in arterial blood gas analyze pH was 7.04, pO<sub>2</sub>: 88.6, pCO<sub>2</sub>: 34.8, and SaO<sub>2</sub>: 77.1%. While serum amylase was (1690 U/L, ref: 30-118), lipase level was elevated (2914 U/L, ref: 6-51). Serum triglyceride levels -5690 mg/dl,Cholesterol levels-435 mg/dl. Transaminase levels were also elevated (ALT: 157 U/L, ref: 1-40: AST: 17, ref: 1-40). Measured serum sodium was 135 mmol/L (ref: 132-136), and corrected serum sodium was 124 mmol/L (Hillier et al., 1999). Chest Xray and abdominal X-ray were normal. USG of the abdomen showed grade 3 hepatosteatosis bulky panceras. Abdominal computed tomography (CT) confirmed pancreatic necrosis consistent with sever acute pancreatitis (Figure 1). Patient was hospitalized in Gastroenterology department with the diagnosis of nonbiliary pancreatitis. The patient had uncontrolled diabetes mellitus and was detected that time only and hyperlipidemia (HbA1c: 7.3%, ref: 4-6; glucose: 452 mg/dL, ref: 74-106; cholesterol: 800 mg/dL, ref: 1-200; triglyceride: 5690 mg/dL, ref: 0-200) and diagnosis was directed to acute severe pancreatitis and multi-organ failure. The serum was lipemic on gross examination (Figure 2).

<sup>\*</sup>Corresponding author: Dr. K. C. Das,

Department of Gastroenterology and Hepatology, Apollo Hospital, Bhubaneswar, Odisha

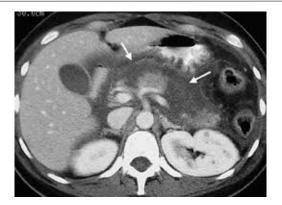

Figure 1. CECT Abdomen (CT index -10)

The patient was kept nil per mouth, NG tube in situ, intravenous fluid therapy with CVP monitoring as there was no oral hypolipediminc drug both startin and fenofibrate started through Ng tube. During the hospital stay, his abdominal pain, triglyceride, and pancreatic enzyme levels did not improve.

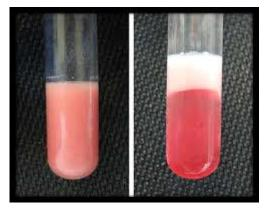

Figure 2. Lipemic Serum

He had abdominal pain, respiratory distress, altered sensorium and low GCS. So he was intubated. He was dialyzed twice, received insulin therapy but heparin was started because he had low BP. Plasmapheresis was planned but he was very sick and succumbed to his condition after 24 hours of hospitalization.

## DISCUSSION

Pancreatitis is a clinical condition characterized with broad inflammation in pancreas. Although biliary stones and alcohol consumption are the major etiologic group of pancreatitis, HTG is a rare but well-known cause of pancreatitis in up to 10% of all cases (Valdivielso et al., 2014). Causes of HTIP can be divided into two main groups: (1) genetic factors: familial combined hyperlipidemia, familial hypertriglyceridemia, familial dysbetalipoproteinemia, and familial chylomicronemia syndrome and (2) secondary factors: untreated/poorly controlled diabetes mellitus (DM), alcohol abuse, pregnancy, and medications (Scherer et al., 2014). Possible mechanism of pancreatitis in hypertriglyceridemic patients is the damage of asinar cells and microvascular membrane due to excessive free fatty acid and lysolecithin formation in pancreatic bed from lipoprotein substrates (Kimura and Mössner, 1996). Initial treatment of HTIP includes pancreas rest (by limiting oral intake, aggressive intravenous hydration, and analgesia) (Scherer et al., 2014). For further treatment of HTIP,

plasmapheresis (Cahalane et al., 2012; Routy et al., 2001; Iskandar and Olive, 2004), heparin infusion (Jain and Zimmerschied, 2009; Sharma et al., 1996; Alagözlü et al., 2006; Aryal et al., 2013; Jain et al., 2007; Monga et al., 2003; Patel, 2012), and subcutaneous heparin (Cheema and Noman, 2012) were reported, but still they are considered as experimental treatment modalities in HTIP (Scherer et al., 2014). Apheresis has been recommended as category III (optimum role of apheresis therapy is not established; individualized decision is necessary) and grade-2C (weak recommendation, low-quality, or very low-quality evidence) for hypertriglyceridemic pancreatitis by American Society for Apheresis. European Atherosclerosis Society (EAS) mentioned apheresis to be able to lower TG levels rapidly in acute settings rather than a standard therapy. Heparin has been reported as controversial because of the hemorrhage into the pancreatic bed in the setting of pancreatitis. Anderson et al. reported standard therapy of intravenous fluids, nil by mouth and supportive care alone was equivalent to the use of dextrose and insulin in resolution of HTG in pancreatitis. It was reported that TG levels below 1772 mg/dL (20 nM) are unlikely to be the primary cause of pancreatitis and most of these patients have also uncontrolled diabetes mellitus as secondary cause (Sandhu et al., 2011). However, TG levels > 1000 mg/dL are considered as a causative reason for HTIP recurrence; this threshold is still arbitrary (Valdivielso, 2014). Hospitalization and nothing by mouth were recommended for patients whose TG levels > 500 mg/dL with abdominal pain (Leaf, 2008). Our patient's TG level was 5690 mg/dL in admission. Serum amylase concentration may be in normal ranges in HTIP (Sharma et al., 1996). Our patient's amylase levels were very high ranges.

### **Prior Publication**

This article has not been published or submitted for publication elsewhere, in whole or in part, before submission to the Case Reports in Critical Care.

### Consent

The authors declare that they have provided written informed consent from the described patient for the case report to be published.

#### **Conflict of Interests**

The authors declare that there is no conflict of interests regarding the publication of this paper.

**Authors' contribution:** Professor DR. Kanhu Charan Das, Dr. Saroja. S. and Dr. Seema Mishra were involved in the clinical assessment and writing this case report. All authors read and approved the final manuscript.

#### Acknowledgements

I would like to extend my thanks for the manuscript to be published.

### REFERENCES

Alagözlü, H., Cindoruk, M., Karakan, T. and Ünal, S. 2006. "Heparin and insulin in the treatment of hypertrigly ceridemia-induced severe acute pancreatitis," *Digestive*  *Diseases and Sciences*, vol. 51, no. 5, pp. 931–933, View at Publisher · View at Google Scholar · View at Scopus

- Aryal, M. R., Mainali, N. R., Gupta, S. and Singla, M. 2013.
  "Acute pancreatitis owing to very high triglyceride levels treated with insulin and heparin infusion," BMJ Case Reports, View at Publisher View at Google Scholar View at Scopus
- Cahalane, A. M., Smith, M. J., Ryan, J. and Maguire, D. 2012. "Acute pancreatitis secondary to gestational hypertriglyceridaemia," Case Reports in Medicine, vol. 2012, Article ID 627890, 5 pages, View at Publisher · View at Google Scholar
- Cheema, U. and Noman, N. 2012. "Subcutaneous heparin for treatment of hypertriglyceridemia-induced pancreatitis," *American Journal of Health-System Pharmacy*, vol. 69, no. 14, pp. 1187–1188, 2012. View at Publisher · View at Google Scholar · View at Scopus.
- Hillier, T. A. Abbott, R. D. and Barrett, E. J. 1999. "Hyponatremia: evaluating the correction factor for hyperglycemia," *American Journal of Medicine*, vol. 106, no. 4, pp. 399–403, View at Publisher View at Google Scholar View at Scopus
- Iskandar, S. B. and Olive, K. E. 2004. "Plasmapheresis as an adjuvant therapy for hypertriglyceridemia-induced pancreatitis," *The American Journal of the Medical Sciences*, vol. 328, no. 5, pp. 290–294, View at Publisher · View at Google Scholar · View at Scopus
- Jain, D., and Zimmerschied, J. 2009. "Heparin and insulin for hypertriglyceridemia-induced pancreatitis: case report," *The Scientific World Journal, vol.* 9, pp. 1230– 1232, View at Publisher · View at Google Scholar · View at Scopus
- Jain, P., Rai, R. R., Udawat, H., Nijhawan, S. and Mathur, A. 2007. "Insulin and heparin in treatment of hypertriglyceridemia-induced pancreatitis," *World Journal* of Gastroenterology, vol. 13, no. 18, pp. 2642–2643, 2007. View at Publisher · View at Google Scholar · View at Scopus
- Kimura, W. and Mössner, J. 1996. "Role of hypertriglyceridemia in the pathogenesis of experimental acute pancreatitis in rats," *The International Journal of Pancreatology*, vol. 20, no. 3, pp. 177–184, 1996. View at Publisher · View at Google Scholar · View at Scopus

- Leaf, D. A. 2008. "Chylomicronemia and the chylomicronemia syndrome: a practical approach to management," The *American Journal of Medicine*, vol. 121, no. 1, pp. 10–12, 2008. View at Publisher ·View at Google Scholar · View at Scopus
- Monga, A., Arora, A., Makkar, R. P. S. and Gupta, A. K. 2003. "Hypertriglyceridemia-induced acute pancreatitis treatment with heparin and insulin," *Indian Journal of Gastroenterology*, vol. 22, no. 3, pp. 102–103, View at Google Scholar · View at Scopus
- Patel, A. D. 2012. "Hypertriglyceridemia-induced acute pancreatitis treatment with insutin and heparin," Indian Journal of Endocrinology and Metabolism, vol. 16, no. 4, pp. 671–672, View at Publisher View at Google Scholar
- Routy, J. P. Smith, G. H. R., Blank, D. W. and Gilfix, B. M. 2001. "Plasmapheresis in the treatment of an acute pancreatitis due to protease inhibitor-induced hypertriglyceridemia," *Journal of Clinical Apheresis*, vol. 16, no. 3, pp. 157–159, View at Publisher · View at Google Scholar · View at Scopus
- Sandhu, S. 2011. A. Al-Sarraf, C. Taraboanta, J. Frohlich, and G. A. Francis, "Incidence of pancreatitis, secondary causes, and treatment of patients referred to a specialty lipid clinic with severe hypertriglyceridemia: a retrospective cohort study," Lipids in Health and Disease, vol. 10, article 157, View at Publisher · View at Google Scholar · View at Scopus
- Scherer, J., Singh, V. P., Pitchumoni, C. S. and Yadav, D. 2014. "Issues in hypertriglyceridemic pancreatitis: an update," *Journal of Clinical Gastroenterology*, vol. 48, no. 3, pp. 195–203, 2014. View at Publisher · View at Google Scholar · View at Scopus
- Sharma, P., Lim, S., James, D., Orchard, R. T., Horne, M., and Seymour, C. A. 1996. "Pancreatitis may occur with a normal amylase concentration in hypertriglyceridaemia," *British Medical Journal*, vol. 313, no. 7067, p. 1265, 1996. View at Google Scholar · View at Scopus
- Valdivielso, P., Ramirez-Bueno, A. and Ewald, N. 2014. "Current knowledge of hypertriglyceridemic pancreatitis," *European Journal of Internal Medicine*, vol. 25, no. 8, pp. 689–694, View at Publisher View at Google Scholar

\*\*\*\*\*\*