

Available online at http://www.journalcra.com

International Journal of Current Research Vol. 9, Issue, 04, pp.48766-48768, April, 2017 INTERNATIONAL JOURNAL OF CURRENT RESEARCH

CASE STUDY

GINGIVAL LICHEN PLANUS

*Dr. Vidhi Soni, Dr. Gaurav Bakutra, Dr. Rashmi Phulari and Dr. Arpan Shah

M.P.Dental College, Vishwajyoti Ashram, Munjhmahuda, Vadodara, Gujarat

ARTICLE INFO

ABSTRACT

Article History: Received 23rd January, 2017 Received in revised form 09th February, 2017 Accepted 14th March, 2017 Published online 20th April, 2017

Key words:

Lichen planus, Gingiva, Excisional biopsy, Histopathology. Lichen planus is an autoimmune muco-cutaneous condition affecting the skin and oral mucosa. The most common oral sites involved are buccal mucosa and tongue, gingiva being confined to only 10% of the oral presentation of the lesion. The purpose of this case report is to report a case of plaque type lichen planus in a 29 year old male patient with the chief complaint of whitish gum in the upper front tooth region since last 9 months. Histopathologic examination with hematoxylin and eosin stain confirmed the diagnosis of lichen planus on gingiva. Topical application of steroids and surgical excision of the lesion are the treatments of choice for such lesion.

Copyright©2017, Dr. Vidhi Soni et al. This is an open access article distributed under the Creative Commons Attribution License, which permits unrestricted use, distribution, and reproduction in any medium, provided the original work is properly cited.

Citation: Dr. Vidhi Soni, Dr. Gaurav Bakutra, Dr. Rashmi Phulari and Dr. Arpan Shah, 2017. "Gingival lichen Planus", International Journal of Current Research, 9, (04), 48766-48768.

INTRODUCTION

Lichen planus derived from the term lichens, which means lace-like pattern produced by symbiotic relation between the algae and fungi colonies found on rock surfaces. Lichen planus is a common chronic mucocutaneous disease, involving the skin and mucosa. It was first described clinically by Wilson in 1869 and histologically by Dubdreuilhin 1906 (Wilson, 1869).Oral lichen planus (OLP) is a chronic, inflammatory muco-cutaneous condition of unknown etiology, with prevalence between 0.2 - 4% in the population (Małgorzata Radwan-Oczkoand Magdalena Mendak, 2011). The usual affected age is between 30-60 years, and it is more frequently seen in females, with male to female ratio of 2:3 (Van der Waal, 2009; Ismail et al., 2007). Intraorally, the buccal mucosa is the most commonly affected site (64.3%), however, the gingiva may be involved with a similar frequency (59.8%), in approximately 10% of the patients the oral lesions are confined to the gingival (Scully and El Kom, 1985). The tongue is involved with decreasing frequency (31.4%) followed by the palate (7.9%) and the lips (5.3%) (Ismail et al., 2007; Plemonset al., 2000; Shaferet al., 2009).

Case report

A 29 year old male patient reported to the department of periodontics and oral implantology with chief complaint of white gums in the upper front tooth region since last 9 months.

Patient showed no relevant medical history and tobacco related habits. Intraoral examination revealed fair oral hygiene and plaque like reticular lesions seen in attached, marginal and interdental gingiva of maxillary right and left central incisor region (Figure 1). The lesions in maxillary central incisor regions were plaque like atrophic (keratotic changes with mucosal erythema) in distribution with erythematous areas present in the interdental areas (confined only to the gingiva). Based on the clinical appearance a provisional diagnosis of atrophic lichen planus of gingiva was established.

Investigations

Hamatologic investigation and excisional biopsy was advised. An excisional biopsy was obtained from maxillary anterior tooth region of the attached gingiva under local anesthesia after thorough oral prophylaxis (Figure 2).

Histopathology (Figure 3)

Histopathologic examination with hematoxylinand eosin staining showed hyperkeratotic stratified squamous epithelium alongwithbasal cell degeneration at few places. A band of chronic lymphocytic infiltration is seen juxtaepithelially throughout the sections. Deeper areas of connective tissue shows presence of parallely arranged collagen fibers with few blood vessels. This histopahologic features were suggestive of lichen planus.

M.P.Dental College, Vishwajyoti Ashram, Munjmahuda, Vadodara, Gujarat.

Treatment

Patient was advised to use topical kenacortOrabase 0.1%ointment (triamcinolone acetonide) followed by excisional biopsy.

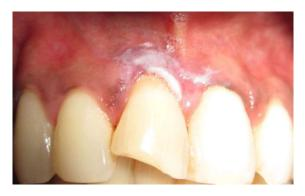

Figure 1. Preoperative view of plaque like OLP lesion in maxillary right central incisor region

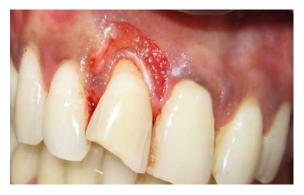

Figure 2. Excisional biopsy of the lesion performed under local anesthesia

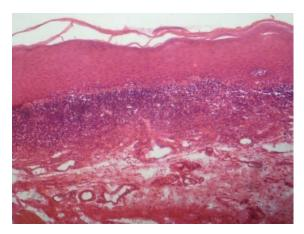

Figure 3. Histopathopathology

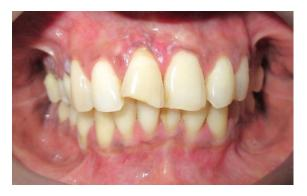

Figure 4. 6 months follow up with no recurrence

Results with follow up (Figure 4)

No recurrence of lesion occurred after 6 months of follow up.

DISCUSSION

The present case report describes a case of atrophic gingival lichen planus. Lichen planus is a benign mucocutaneous condition. Among the various forms of OLP (reticular, patch, atrophic, erosive, and bullous), atrophic lichen planusis not as common as the reticular form, but it is of more clinical significance for the patient as these lesions are mostly symptomatic. In the present case, patient showed atrophic, erythematous areas, with central ulceration of varying degrees on the gingiva. The etiology of lichen planus involves a cellmediated immune response which induces degeneration of the basal cell layer of the epithelium (Greenberg and Glick, 2003). Mental stress, malnutrition, infection (viral), mechanical trauma and tobacco use are the precipitating factors of OLP (Lundqvist et al., 2006; LiveiraAlves et al., 2010). OLP with manifestation confined to the gingiva may be clinically characterized by presence of erythema (atrophic lichen planus), presence of ulcerations (erosive and/or ulcerated lichen planus), or vesiculobullous lesions (bullous lichen planus) (Salgado et al., 2013). The rate of malignant transformations is demonstrated to be between 0.3%-10% (Holmstrup et al., 1988). OLP may be associated with pain or burning sensation and discomfort, which interferes with the mastication (Greenberg and Glick, 2003). The differential diagnosis of OLP, presenting as white patches or hyperkeratosis, is broad lichenoid lesions. leukoplakia, and includes lupus erythematosus, chronic ulcerative stomatitis, and malignancy (Greenberg and Glick, 2003). The treatment for OLP is usually directed towards the relief of symptoms and remission of the lesions. Surgical excision, cryotherapy, CO2 laser, Nd:YAG laser has been used in the treatment of OLP. (Jayachandran and KoijamSashikumar, 2012) Photochemotherapy, corticosteroid, immunosuppressants, retinoids are also the treatments of choice for such lesions (Jayachandran and KoijamSashikumar, 2012). Initially patient was advised to use topical corticosteroids i.e., kenacortOrabase 0.1% ointment. Topical corticosteroids are commonly used in the treatment of oral LP to reduce pain and inflammation. Triamcinolone acetonide is frequently used either in Orabase or as lozenges with the beneficial effect. A number of investigations have determined the efficacy of triamcinolone acetonide 0.1% suspension in the treatment of OLP (Lodi et al., 2005).

Conclusion

In spite of correct diagnosis and the treatment plan, management of these cases remains challenging for the clinician. Further research is required to provide appropriate treatment for these patients.

REFERENCES

Greenberg MS, Glick M. Red and White lesions of the oral mucosa. Burket's, Oral medicine.10th ed. Elsevier 2003.

- Holmstrup P, Thorn JJ, Rindum J *et al.* 1988. Malignant development of lichen planus affected oral mucosa. *J Oral Pathol.*, 17(5): 219–225.
- Ismail SB, Kumar SK, Zain RB. 2007. Oral lichen planus and lichenoid reactions: etiopathogenesis, diagnosis,

management and malignant transformation. J Oral Sci., Jun; 49(2):89-106.

- Jayachandran S, KoijamSashikumar S. 2012. Management of Oral Lichen Planus: A Clinical Study. *JIMSA*, 25(3):205-208.
- LiveiraAlves MG, Almeida JD, Balducci I *et al.* 2010. Oral lichen planus: a retrospective study of 110 Brazilian patients. *BMC Res Notes*, 3: 157.
- Lodi G, Scully C, Carrozzo M *et al.* 2005. Current controversies in oral lichen planus: Report of an international consensus meeting. Part 2. Clinical management and malignant transformation. *Oral Surg Oral Med Oral Pathol Oral RadiolEndod.*, 100:164-78.
- Lundqvist EN, Wahlin YB, Bergdahl M et al. 2006. Psychological health in patients with genital and oral erosive lichen planus. *J EurAcadDermatolVenereol.*, 20(6): 661–666.
- MałgorzataRadwan-Oczko, Magdalena Mendak. 2011. Differential diagnosis of oral leukoplakia and lichen planus

- on the basis of literature and own observations. *J Stoma*, 64, 5-6: 355-370.

- Plemons JM, Gonzales TS, Burkhart NW. 2000. Vesiculobullous diseases of theoralcavity. *Periodontol.*, Oct;21:158-75.
- Salgado DS, Jeremias F, Marisa V. Capela, *et al.* 2013. Plaque control improves the painful symptoms of oral lichen planus gingival lesions. A short-term study. *J Oral Pathol Med.*, 42: 728–732.
- Scully C, El Kom M. 1985. Lichen planus: review and update on pathogenesis. *J Oral Pathol.*,14: 431–58.
- Shafer, Hine M, Levy B. 2009. Diseases of the skin.Shafer's.text book of oral pathology.6th ed. Elsevier.
- Van der Waal I. 2009.Oral lichen planus and oral lichenoid lesions; a critical appraisal with emphasis on the diagnostic aspects. *Med Oral Pathol Oral Cir Bucal.*, Jul 1;14 (7):E310-4.
- Wilson E.1869. Oral lichen planus. JCutanMedDisSkin, 117-32.
