



International Journal of Current Research Vol. 15, Issue, 04, pp.24271-24275, April, 2023 DOI: https://doi.org/10.24941/ijr.45046.04.2023

## **RESEARCH ARTICLE**

# SINGLE CENTRED PROSPECTIVE CONTROLLED STUDY ON NAIL FOLD CAPILLAROSCOPY AND CORRELATION WITH NAIL MICROVESSEL DENSITY IN PSORIATIC PATIENTS IN CENTRAL INDIA

<sup>1</sup>Dr. Sonali Gupta, <sup>2</sup>Dr. Poonam Singh, <sup>3</sup>Dr. Garima Goel, <sup>4\*</sup>Dr. Shreya, K., <sup>5</sup>Dr. Dinesh P Asati and <sup>6</sup>Dr. Kapil Baheti

<sup>1</sup>MD Dermatology, AIIMS PG, Saket nagar, Bhop al-462020, MP; <sup>2,5</sup>MD dermatology, AIIMS Bhopal, A91 near AIIMS campus, Emarald park, bhopal-462026, MP; <sup>3</sup>MD Pathology and Lab Medicine; <sup>4</sup>MD Dermatology, AIIMS PG Saketnagar Habibganj, 462020, MP; <sup>6</sup>MD dermatology, AIIMS Bhopal, Saketnagar Habibganj, 462020, MP

#### ARTICLE INFO

#### Article History:

Received 19<sup>th</sup> Ianuary, 2023 Received in revised form 10<sup>th</sup> February, 2023 Accepted 11<sup>th</sup> March, 2023 Published online 18<sup>th</sup> April, 2023

#### Key words:

Psoriasis, Nail Fold Capillaroscopy, Mean Capillary Density, Obesity, Nail Micro Vessel Density.

\*Corresponding Author: Shreya, K.,

#### **ABSTRACT**

Background: Psoriasis involves vasculature in the very early stages of the disease leading to impaired capillary permeability, decreased density of capillaries and loss of adhesion between endothelial cell and the matrix of papillary dermis. It is hypothesized that early endothelial dysfunction can be detected at the level of dermal capillary microvasculature. If these changes can be detected and quantified early they would help in the early diagnosis of psoriasis, course of the disease and response to the treatment. *Methods:* Single centred prospective controlled study was conducted on 100 patients with psoniasis attending the outpatient department of dermatology between March 2021 and August 2022. Inclusion criteria involved patients above 10 years of age and less than 80 years of age with moderate to severe psoriasis with or without psoriatic arthritis and PASI≥10 or BSA >10% and off systemic treatment for a minimum of 4 weeks. Controls were selected from individuals who had never been diagnosed with psoriasis. Data recorded was statistically analysed by using Chi-square (for ordinal data) or by t-test (for continuous data) and by non-parametric test. A p value < 0.05 was considered as statistically significant for this purpose. Results: The mean age of cases was  $39.00 \pm$ 13.93 years and mean age of the control group was  $40.31 \pm 17.40$ . Most of the patients affected with psoriasis were in the age group of 30-60 years with a male predominance (M:F-1.5:1). 5% of the cases had bizarre morphology with a relatively lower MCD 6.6/mm than in the controls 8.41/mm. 20.0% and 17% of the cases had dilated Capillaries, tortuous capillaries respectively, while 13% and 11% cases showed haemorrhages and avascular areas respectively. Micro vessel density of psoriatic plaques quantified by IHC showed no significant correlation with any of the capillaros copic findings. Conclusion: Evidences gathered support the role of NVC in the assessment of peripheral microcirculatory changes associated with systemic diseases. They provide a window for the visualisation of dermal capillaries, their morphological alterations and structural abnormalities, along with real time assessment of their functional dynamics.

Copyright©2023, Sonali Gupta et al. This is an open access article distributed under the Creative Commons Attribution License, which permits unrestricted use, distribution, and reproduction in any medium, provided the original work is properly cited.

Citation: Dr. Sonali Gupta, Dr. Poonam Singh, Dr. Garima Goel, Dr. Shreya, K., Dr. Dinesh P Asati and Dr. Kapil Baheti. 2023. "Single centred prospective controlled study on rail fold capillaroscopy and correlation with nail microvessel density in psoriatic patients in central India". International Journal of Current Research, 15, (04), 24271-24275.

# **INTRODUCTION**

P soriasis is a chronic disease with a varying world-wide prevalence of 0.1 to 11 8% of general population affecting individuals in their third or fourth decade with males being affected two times more commonly than females. It is a chronic, immune-mediated, proliferative disorder with polygenic inheritance combined with environmental triggers such as trauma, infections, drugs, psychological stress. Psoriasis vulgaris is considered as an independent risk factor attributing to increase risk of obesity, diabetes mellitus, dyslipidaemia eventually increasing risks of stroke, myo cardial infarction. Early endothelial dysfunction is considered to play role in the pathogenesis of atheros clerosis and several studies demonstrate impaired endothelial function in moderate to severe psoriasis/psoriatic atthritic patients (1).

Atherosclerosis is shown to be caused by transfer of inflammatory cells and cytokines from the skin to endothelial tissue and internal organs leading to systemic inflammation. Psoniasis involves vasculature in very early stages of the disease leading to impaired capillary permeability, decreased density of capillaries and loss of adhesion between endothelial cell and matrix of papillary dermis (2). It is hypothesized that early endothelial dysfunction can be detected at the level of dermal capillary microvasculature. If these changes can be detected and quantified early they would help in early diagnosis of psoniasis, course of the disease and response to the treatment. Nailfold capillaroscopy is a non-invasive technique for the assessment of peripheral microcirculation by evaluating the morphology of dermal papillary capillaries. In this study we are including a qualitative descriptive analysis of morphology of the nailfold capillaries and quantitative changes (frequency, extent) in capillary patterns and

further correlating these findings with microvessel density in skin biopsy samples. Very few studies have used NFC to quantify the capill aros copic patterns and correlate these changes.

## **METHODS**

Single centred prospective controlled study was conducted on 100 patients with psoriasis attending the outpatient department of dermatology between March 2021 and August 2022 after IHEC approval. Inclusion criteria involved patients above 10 years of age and less than 80 years of age with moderate to severe pso iasis with or without psoriatic arthritis and PASI≥10 or BSA >10% and off systemic treatment for a minimum of 4 weeks. Patients were excluded if they had diabetes mellitus, hypertension, connective tissue disorders or any other inflammatory disease. Additionally patients who had undergone cosmetic procedure of nails in the last 4 weeks were excluded. Controls were selected from individuals who had never been diagnosed with psoriasis. The sample size was calculated based on the prevalence in central India using the formula described by Kelsey et. al. After obtaining informed consent from study participants, data was collected on a present proforma on age, gender, duration of illness, comorbidities and history of precipitating factors. Detailed general and cutaneous examination was done and Psoriasis Area and Severity Index (PASI), nail involvement, Nail (NAPSI), joint involvement were documented.

Cases and controls were asked to be seated at room temperature of 24 °C for 30 minutes and then subjected to detailed nailfold capillaros copic examination. Nailfold capillaros copic abnormalities on second to fifth fingers were studied using a USB microscope (Dinolite) (Figure 1) under polarised light and photographed. Quantitative parameters including mean capillary density and qualitative parameters including dilated and tortuous, giant capillaries, neo angiogenesis, presence/absence of a subpapillary plexus and avascular areas were assessed. Images were subsequently coded and stored. Further skin biopsy samples were taken from patients of psoriasis for assessment of microvessel density with CD31 marker using a semi-automated immunostainer VENTANA Benchmark XT (Ventana Medical Systems Inc. Tucson, Arizona)(Figure 2) and MVD was compared with nail fold capillaroscopic changes.

**Data Analysis:** Data was stored in Microsoff excel and categorised. This categorized data was cross-tabulated against another variable of interest. These cross tables were statistically analyzed by using Chisquare (for ordinal data) or by t-test (for continuous data) and by non-parametric test. A p value<0.05 was considered as statistically significant for this purpose.

## **RESULTS**

The mean age of cases was  $39.00 \pm 13.93$  years and mean age of the control group was  $40.31 \pm 17.40$  years with no statistical difference between both the groups (p value- 0.557) and a male: female ratio of 2.3 for cases and 1.5 for controls. Majority of the patients (77.0%) had Chronic Plaque psoriasis with mean PASI of  $19.29 \pm 14.75$ (Table 1).11% of psoriasis patients had psoriatic arthritis out of which 4% patients had DIP joint involvement. There was a significant difference between the 2 groups in terms of PASI (W = 745.500, p = 0.005), with the median PASI being highest in the group with joint involvement (Table 2) (Figure 3). 58% of them had nail involvement with NAPSI values ranging from 1-114. The mean NAPSI score of the cases was 17.02. A moderate positive correlation was found between NAPSI and PASI, and this correlation was statistically significant (tho = 0.55, p = <0.001) (Figure 4).No statistically significant association was seen between MVD values ascertained by IHC with PASI score (Figure 5).

#### Na ilfold capilla ros copi c changes in cases and controls:

 The mean MCD was found to be 6.6/mm relatively less er than in controls 8.41/mm (p = <0.001) and was found to be least in the</li>



Figure 1. USB Dinolite Microscope



Figure 2. VENTANA Benchmark XT auto mated immunostainer

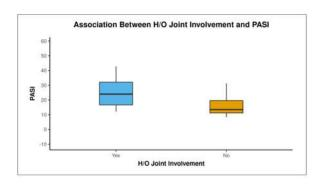

Figure 3. Association between joint involvement and PASI

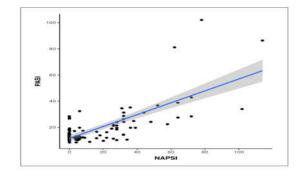

Figure 4. Association between PASI and NAPSI

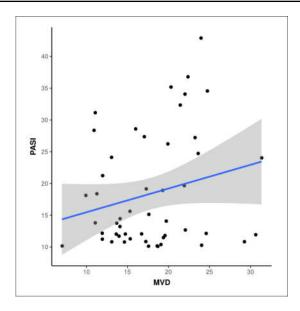

Figure 5. Association between PASI and MVD

erythrodermic variant (5.33/mm) followed by the pustular variant (5.75/mm). Further the capillary loop density decreased with increase in PASI and NAPSI values (correlation coefficient-0.5).

- 20.0% of the cases had dilated capillaries while 6.0% of the participants in the control group had dilated capillaries (p = 0.003). Greater number of dilated capillaries were seen in patients with more clinically severe disease in terms of PASI and nail involvement (value 0.001). However no significant correlation between number of dilated capillaries and involvement of DIP joint was seen.
- 17.0% of the participants in the case group had tortuous capillaries while 6.0% of the participants in the control group had tortuous capillaries (χ2 = 5.944, p = 0.015). A significant correlation was seen between the number of tortuous capillaries and nail involvement in terms of NAPSI (p value-0.025) but not with PASI or DIP joint involvement.
- 13.0% and 35% of the participants in the case group had haemorrhages and visible subpapillary plexus are respectively when compared to 3.0% and 13% of the participants in the control group. 10% patients had ramified capillaries while none were seen in the control group with a statistically significant difference between the groups (χ2 = 10.526, p = 0.001). No significant correlation was seen with their presence and PASI, NAPSI, and DIP joint involvement.
- 11 % of the patients had avascular areas while none of the participants in the control group had avascular areas (χ2 = 11.640, p = <0.001). The presence of avascular areas was seen relatively more in the patients of pustular psoriasis (75%). Further increase in avascular areas was seen in patients with greater PASI and NAPSI scores (p = 0.001) (Table 3)(Figure 6,7)</li>

Relation between MVD of psoriatic plaques with nailfold capillaroscopic changes: Micro vessel density of psoriatic plaques quantified by IHC showed no significant correlation with any of the capillaroscopic findings (Table 4)(Figure 8).

## DISSCUSSION

The mean age (39 years) observed in patients of psoriasis in our study was in concordance with study done by Bilac et al (3) and few other studies done in north India (4,5) with similar peak onset of disease around third and fourth decade. In our study, 11% of patients with psoriasis had psoriatic arthritis out of which 5% of the patients had DIP joint involvement. These were in concordance with a recent review published on 20 epidemiologic studies that showed the prevalence of psoriatic arthritis to be around 7% to 26% (6).

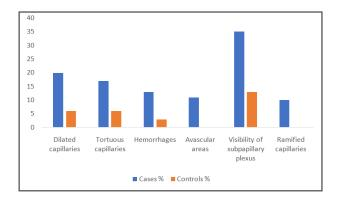

Figure 6. Nailfold capillaroscopic changes in cases and controls

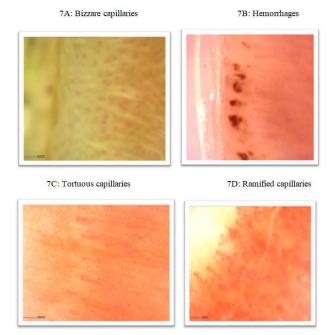

Figure 7. Morphological changes in psoriatic patients

Table 1. Illness details

ILLNESS DETAILS	$MEAN \pm SD$
BSA (%)	$22.31 \pm 19.29$
Duration of illness (yrs.)	$5.88 \pm 5.55$
Precipitating Factors (Yes)	34 (34.0%)
PASI	$19.29 \pm 14.75$
H/O Joint Involvement (Yes)	11 (11.0%)
DIP Joint Involvement (Yes)	5 (5.0%)
Comorbidities	
None	95 (95.0%)
Hy pothy roid	5 (5.0%)
Smoking (Yes)	17 (17.0%)
Nail Involvement (Yes)	58 (58.0%)
NAPSI	$17.02 \pm 23.90$
Clinical Variant	
Chronic Plaque	77 (77.0%)
Guttate	12 (12.0%)
Pustular	4 (4.0%)
Ery throde mic	3 (3.0%)
Elephantine	2 (2.0%)
Palmoplantar	2 (2.0%)
H/O Pustules (Yes)	9 (9.0%)
Metabolic syndrome	24 (24%)

The mean PASI (28.92)in our study was higher in patients with psoriatic arthritis when compared to patients without arthritis (18.10) with a significant p value. This was similar to results of a meta-analysis (7) which concluded that more extensive skin disease is associated with psoriatic arthritis.

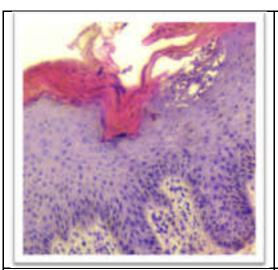

Figure 8A. Micro photograph sho wing marked hyperkeratosis, parakeratosis, hypogranulosis, epidermal neutrophilic abscess and acanthosis in a case of Pso riasis (H and E 100x)

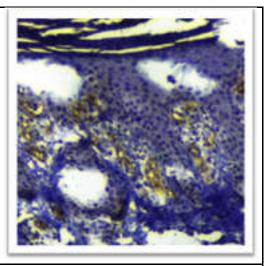

Figure 8B. Micro vessel density assessment by CD31 in the papillary dermis of a case of Psoriasis (DAB 100 x)

Table 2. Correlation between Joint involvement and PASI

PASI	H/O Joint I nvolvement		Wilcoxon-Mann-Whitney U Test	
	Yes	No	W	p value
Mean (SD)	28.92 (19.73)	18.10 (13.70)	745.500	0.005
Median (IQR)	24 (16.65-32.1)	13.5 (11.2-19.6)		0.003

Table 3. Morphology of capillaries in cases and controls

Morphology of capillaries	Cases	Controls	
Capillaroscopy: Shape			0.098
Inverted U	95 (95.0%)	100 (100.0%)	
Bizzare	5 (5.0%)	5 (5.0%)	
Capillar oscopy: Density (/mm)***	$6.60 \pm 0.93$	$8.41 \pm 0.77$	< 0.001
Dilated Capillaries	20 (20.0%)	6 (6.0%)	$0.003^{3}$
Tortorous Capillaries	17 (17.0%)	6 (6.0%)	$0.015^{3}$
Hemorrhages	13 (13.0%)	3 (3.0%)	$0.009^{3}$
Avascular Areas	11 (11.0%)	0 (0.0%)	< 0.001
Visibility of Subpapillary	35 (35.0%)	13 (13.0%)	< 0.001
Ramified Capillaries	10 (10.0%)	0(0.0%)	$0.001^3$

Table 4. Association of nailfold capilla ros copic changes and MVD

Capillar oscopy: Density (/mm)	Correlation Coefficient (rho) = $-0.14$	0.315
Capillar oscopy: Dilated Capillaries		$0.641^3$
Pre sent	$18.67 \pm 5.21$	
Absent	$17.69 \pm 5.53$	
Capillar oscopy: Torturous Capillaries		$0.695^3$
Pre sent	$18.76 \pm 6.57$	
Absent	$17.70 \pm 5.31$	
Capillar oscopy: haemorrhages		0.497°
Pre sent	$19.13 \pm 6.23$	
Absent	$17.70 \pm 5.40$	
Capillar oscopy: Avascular Areas		0.431 <sup>3</sup>
Pre sent	$19.42 \pm 5.93$	
Absent	$17.71 \pm 5.44$	
Capillar oscopy: Visibility of Subpapillary Plexus		0.8913
Pre sent	$17.69 \pm 5.67$	
Absent	$17.92 \pm 5.41$	
Capillar oscopy: Ram ified Capillaries		0.3173
Present	$22.22 \pm 9.90$	·
Absent	$17.57 \pm 5.09$	

Majority (58.0%) of the participants in our study had nail involvement with the mean NAPSI being  $17.02 \pm 23.90$  with a moderate positive correlation between NAPSI and PASI. (rho = 0.55, p = <0.001). This was in concordance with study by Esteve et al (8) with similar prevalence.

#### NAILFOLD CAPILLAR OSCOPY

Nailfold capillaroscopy showing morphology of capillaries of controls and patients: All the controls and 95% of the patients had inverse U shaped capillaries with 5% patients having bizzare morphology.

This was lesser than the study results obtained by Sivashankari et al(9) and Kamboj et al(1) who reported 15% of the patients with bizarre morphology. The reason for bizarre morphology was assumed probably due to changes in vascular morphology leading to the pathology of psoriasis.

Nailfold capillaros copy showing mean capillary loop density in cases and controls: In our study results similar to study results by Bhu shan et al. the mean MCD was 6.6/mm that was relatively lesser than in the controls 8.41/mm (W = 80.8.000, p = <0.001). The MCD was found to be least in the erythrodermic variant (5.33/mm) followed by the pustular variant (5.75/mm). Further the capillary loop density decreased with increase in PASI and NAPSI values (correlation coefficient-0.5). Our findings of diminution in both nailfold capillary bed density and dimensions of the arterial and venous capillary limbs suggest that vascular injury, previously noted in ultrastructural studies, may play a part in the pathogenesis of psoniatic arthritis.

Nailfold capillaros copy showing dilated capillaries in cases and controls: A positive correlation between dilated capillaries in cases with PASI values was observed in concordance with study results by Sivashankari et al(10) who reported 14 out of 42 patients with psoriasis had dilated capillaries in the range of 11-15 microns. However no correlation was seen with DIP joint involvement probably due to very limited number of patients with psoriatic arthritis in our study population. Further the available USB microscope could not measure the exact diameters of the afferent and the efferent limb diameters of the capillaries hence leading to probable errors.

Nailfold capillaroscopy showing presence of tortuous capillaries in cases and controls: Our study results obtained are similar to results by Riberio et al who reported tortuous capillaries in 17.3% of patients but less er than the results by Santosh et al where tortuous capillaries were reported in 25% of the patients. Both the authors Santosh et al and Elmesiry et al observed no correlation between the tortuosity of capillaries and skin disease severity similar to our results. Tortuous capillaries are most important finding of nail fold capillaroscopy and may be most important contributing factor in pathology of psoriasis as they indicate neo angiogenesis.

Nailfold capilla ros copy showing presence of haemorrhages in cases and controls: We found no significant correlation with presence of haemorrhages and PASI, NAPSI, and DIP joint involvement. This was in concordance with study results obtained by Kamboj et al (1) where haemorrhage was seen in 10% patients of all types of psoriasis. Presence of haemorrhages is considered an indicator of early vascular damage. Vascular injury occurs to a greater extent leading to leakage of red blood cells out of capillaries presenting as haemorrhagic areas on NFC in psoriasis.

Nailfold capillaroscopy showing avascular areas in cases and controls: The presence of avascular areas was seen relatively more in the patients of pustular psoriasis (75%). Further increase in avascular areas was seen in patients with greater PASI and NAPSI scores (p =0.001). The presence of avascular areas can be explained by the sluggishness of blood flow leading to raised levels of angiogenic factors such as transforming growth factor beta, platelet-derived growth factor and vascular endothelial growth factor affecting the morphology and physiology of the capillaries.

Nailfold capilla ros copy findings with visibility of subpapillary plexuses in cases and controls: Our results were in concordance with results by Kamboj et al that reported the presence of subpapillary plexus in 40% patients highest being in erythrodermic psoriasis. Sluggishness of blood flow and neo angiogenesis were probably the reasons for visibility of subpapillary plexuses.

Association between micro vessel density and NFC changes: Micro vessel density of psoriatic plaques quantified by IHC showed no significant correlation with any of the capillaroscopic findings. No studies in literature have compared NFC findings with MVD in psoriasis plaques. Overexpression of VEGF correlates well with increased MVD in lesional skin of psoriasis patients. Raised serum VEGF levels also result in microcirculatory changes in the nailfold capillaries. As NFC is a non-invasive technique NFC changes can act as prognostic markers for angiogenic therapy, especially in early stages to min imize the progression of disease to more severe stages.

#### Limitations

We could not assess the diameters of afferent and efferent limbs of capillaries as available instrument used was USB micro scope.

- NFC changes with disease progression and changes before and after treatment could not be evaluated due to no follow up.
- Due to limited resources, Immun ohisto chemistry of skin biopsy specimens could be carried out on only 50 patients with psoriasis.
- The study included few patients with DIP joint involvement and hence correlation of NFC changes specifically with DIP joint involvement was limited

# CONCLUSION

It can be concluded that NFC can help predict the clinical course as well as help prognosticate follow up of patients with psoriasis to psoriatic arthritis. Therefore earlier institution of therapy can limit the progression of the disease. To our knowledge this was first observational study to correlate the nail fold capillaros copic changes with MVD in psoriatic plaques.

### REFERENCES

Kamboj P. 2013. A study of nail fold capillaros copy in psoriasis.

Fink C, Kilian S, Bertlich I, Hoxha E, Bardehle F, Enk A, Haenssle HA. Evaluation of capillary pathologies by nailfold capillaroscopy in patients with psoniasis vulgaris: study protocol for a prospective, controlled exploratory study. BMJ Open. 2018 Aug 10;8(8): e021595.

Bilac C, Ermertcan AT, Bilac DB, Deveci A, Horasan GD. The relationship between symptoms and patient characteristics among ps oriasis patients. Indian J Dermatol VenereolLeprol2009;75:551

Okhandi ar RP, Banerjee BN. Pso riasis in the tropics: An epidemio logical survey. *J Indian Med Asso c.* 1963;41:550–6.

Bedi TR. Psonasis in north India. Geographical variations. *Dermatologica*. 1977;155:310–4.

Prey S, Paul C, Bronsard V, et al. Assessment of risk of psoriatic arthitis in patients with plaque psoriasis: a systematic review of the literature. *J EurAcad Dermatol Venereol*. 2010;24(suppl 2):31–5

Pouw J, N, Jacobs M, E, Balak D, M, W, van Laar J, M, Welsing P, M, J, Leijten E, F, A: Do Patients with Psoriatic Arthritis Have More Severe Skin Disease than Patients with Psoriasis Only? A Systematic Review and Meta-Analysis. Dermatology 2022. doi: 10.1159/000524231

Esteve S, A, Coto-Segura P, Drake M, Galache C, Martínez-Borra J, et al. Nail psoriasis in individuals with psoriasis vulgaris: a study of 661 patients. *ActasDermosifiliogr*. 2011;102:365–372.

Ribeiro CF, Siqueira EB, Holler ÅP, Fabrício L, Skare TL. Periungual capillaros copy in psoriasis. An Bras Dermatol. 2012 Jul-Aug; 87(4):550-3. doi: 10.1590/s0365-05962012000400005. PMID: 22892767.

Bardehle F, Sies K, Enk A, Rosenberger A, Fink C, Haenssle H. Nailfold video capill aros copy identifies micro vascular pathologies in pso riasis vulgaris: Results of a prospective controlled study. J Dt sch Dermatol Ges. 2021 Dec;19(12):1736-1744.