



#### International Journal of Current Research

Vol. 16, Issue, 09, pp.29850-29851, September, 2024 DOI: https://doi.org/10.24941/ijcr.47777.09.2024

## **REVIEW ARTICLE**

# A CASE REPORT ON THE USE OF HOMEOPATHIC MEDICINE TO TREAT DERMATOPHILOSIS IN A MURRAH BUFFALO

<sup>1,\*</sup>Jibachha, S., <sup>2</sup>Kumar, S.P. and <sup>2</sup>Kumari, S. J.

<sup>1</sup>Jibachha Veterinary Hospital Research and Training Center (p) Ltd.Bharatpur-4, Chitwan, Nepal <sup>2</sup>Jibachha Veterinary Hospital (p) Ltd. Jhamshikhel, Lalitpur, Nepal

#### ARTICLE INFO

# Article History: Received 20<sup>th</sup> June, 2024 Received in revised form 19<sup>th</sup> July, 2024 Accepted 10<sup>th</sup> August, 2024

Accepted 19<sup>th</sup> August, 2024 Published online 30<sup>th</sup> September, 2024

#### Key words:

Buffaloes, Dermatophilosis, Skin, Scabs, Homeopathy Medicine.

\*Corresponding author: *Jibachha* 

#### **ABSTRACT**

A three and a half-year-old pregnant (5 months) graded Murrah buffalo was brought to Jibachha veterinary hospital research & training center (P)Ltd. Chitwan, Nepal with the history of dirty yellow-colored scabs and crusts all over the body. The present case was tentatively diagnosed as Dermatophilosis by clinical examination when skin scraping was negative for mites and fungus. The animal was treated with homeopathic remedies, which was selected by using homeopathic software. Sulphur 200 C, Thuja Occidentalis -30, Graphite-200 C, Psorinum 200 C, and Ferrum Phos-30 combined and given @10 drops three times a day and an external application of a solution of Calendula Q and Thuja Q combined with water once a day. Complete recovery was noticed after eighteen days of therapy.

Copyright©2024, Jibachha et al. This is an open access article distributed under the Creative Commons Attribution License, which permits unrestricted use, distribution, and reproduction in any medium, provided the original work is properly cited.

Citation: Jibachha, S., Kumar, S.P. and Kumari, S. J. . 2024. "A case report on the use of homeopathic medicine to treat dermatophilosis in a murrah buffalo.". *International Journal of Current Research*, 16, (09), 29850-29851.

# INTRODUCTION

A three and a half-year-old, pregnant (5 months) graded Murrah buffalo, wasreferred to Jibachha Veterinary Hospital research & Training Center (P) Ltd. Bharatpur-4, Chitwan, Nepal from Bharatpur-8, Parasnagar, Chitwan, Nepal with the history of filthy yellow scabs and crusts all over the body. Upon clinical examination, the animal's skin had papules as well as unclean, yellowish to brown scabs and crusts throughout its body and scabs and crusts were difficult to remove(Figure 1 and 2). Skin scrapings were taken to ruled out mites and fungi. Vital signs such as heart rate and pulse rate were normal and appetite was also normal. In order to look for the presence of mites or fungi, the skin scrapings were also examined under direct microscopy with 10% potassium hydroxide. Excision of the skin did not uncover any fungal or mite infections.

# TREATMENT AND DISCUSSION

The animal was treated with using homeopathic remedies selected with the use of homeopathic software (Fig 3). Sulphur 200 C, Thuja Occiden-talis-30, Graphite-200 C, Psorinum 200 C, and Ferrum Phos-30 combined and given @10 drops three

times a day and an external application of a solution of Calendula Q and Thuja Occiden-talis Q combined with water once a day for 10 days, After the animal received medication for ten days, there was a discernible improvement. The animal condition was improved uneventfullyafter eighteen days of therapy (Fig 4 & 5). A skin condition that affects cattle in tropical nations that is economically significant is called bovine dermatophilosis (Tresamol and Saseendranath, 2015). There are no reports of a dermatophilosis outbreak in Nepal. The disease is more common in animals kept in warm, humid environments. The disease has not been recorded in Nepal;however, it has been reported to be more common in India during the post-monsoon season (Ranjithkumar et al., 2012b).

Bovine dermatophilosis considered as economically important diseases of cattle in tropical countries (Tresamol and Saseendranath, 2015). There are no reports of a dermatophilosisoutbreak in Nepal. The disease was morecommon in animals kept in warm humidenvironments. The disease has not been recorded in Nepal; however, it has been reported to bemore common in India during the post-monsoon season (Ranjithkumar et al., 2012).



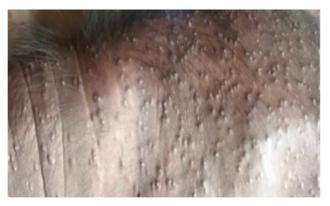

Fig. 1 and 2. Animal with scabs and crusts (Day 0)



Fig. 3. Homeopathy software reparatory





Fig.4 & 5. After 18 days

According to M. Ranjithkumar *et al.*, (2018), the animal was successfully treated oxytetracycline, normal saline, and chlorpheniramine maleate. Under field conditions a single injection of long acting Oxytetracycline was found effective in treating dermatophilosis (llemobade *et al.*, 1979). Other cases were alsoreported. But none of them involved the use of homeopathic medicine, so this is likely the first instance where homeopathy was successfully used at a low cost. This study details the occurrence of dermatophilosis in a buffalo and details its full clinical recovery after homeopathic treatment from Nepal.

### REFERENCES

Ilemobade, A.A., E.O. Gyang, S.A. Bida and P.B. Addo. 1979. Cure of Dermatophilosis congolensis infection in cattle by long acting oxytetracycline. *Res. Vet. Sci.*, 27(3): 302-305.

Ranjithkumar, M\*, M. Saravanan, S. Krishnakumar, H. Pushkin Raj, R. Saahithya and S. Satheshkumar. 2018. dermatophilosis in a buffalo: A case report. Buffalo Bulletin. Vol.37

Ranjithkumar, M., G. Balasubramanium and P. Ganapathi. 2012b. Occurrence of Dermatophiluscongolensis infection in white cattle of Tamilnadu. *In Proceedings of 30<sup>th</sup>Convention of Indian Society for Veterinary Medicine and National Symbosium*, Aizwal, Mizoram, India

Tresamol, P.V. and M.R. Saseendranath. 2015. Diagnosis of dermatophilosis in dairy cattle in Kerala, India. *Indian J. Anim. Res.*, 49(5): 709-712.