



International Journal of Current Research

Vol. 16, Issue, 11, pp.30640-30642, November, 2024 DOI: https://doi.org/10.24941/ijcr.48034.11.2024

RESEARCH ARTICLE

PLEOMORPHIC CARCINOMA OF THE LUNG AN INTERESTING CASE REPORT

Efstathios K. Metaxas,^{1,*} Dimitrios Paschalinos,¹Symeon Patsos,¹Nikolaos Pliakos¹George Karakaidos,¹ Theodosios Kantas,¹ Panagiota Pantoula,²Ioannis Provatas,²Evangelos Georgios Fergadis,³Nikolaos Tzatzadakis,¹Stylianos Zaragkas and ¹Athanasios Stathoulopoulos¹

¹Department of Thoracic Surgery, General Hospital of Nicaea-Piraeus, Greece ²Department of Pathology, General Hospital of Nicaea-Piraeus, Greece ³Department of Oncology, Metaxa Cancer Hospital, Piraeus Greece

ARTICLE INFO

Article History:

Received 14th August, 2024 Received in revised form 27th September, 2024 Accepted 20th October, 2024 Published online 30th November, 2024

Key Words:

Pleomorphic Carcinoma of the Lung.

*Corresponding author: Efstathios K. Metaxas

ABSTRACT

It is about a 45yearold malewho underwent urgently right thoracotomy for destroyed right upper lobe lung in sepsis. Patient underwent right upper lobectomy uneventfully. The pathology report showed pleomorphic carcinoma of the lung. Withina twenty day periodpost surgery patient developed local recurrence of the carcinoma involving superiorly the lower right lobe. Redo right thoracotomy was decided and wedge resection of the tumor was uneventfully excised. Patient underwent immediately chemotherapy and twenty four months post therapy is asymptomatic and disease free. Protocols and guidelines really help to organize a strategic plan for effective therapy for patients with cancer. Perhaps we should keep in our mind that there not only diseases but also patients who respond differently to therapies. It is an interesting case report.

Copyright©2024, Efstathios K. Metaxas et al. This is an open access article distributed under the Creative Commons Attribution License, which permits unrestricted use, distribution, and reproduction in any medium, provided the original work is properly cited.

Citation: Efstathios K. Metaxas, Dimitrios Paschalinos, Symeon Patsos, Nikolaos Pliakos, George Karakaidos et al. 2024. "Pleomorphic carcinoma of the lung an interesting case report.". International Journal of Current Research, 16, (11), 30640-30642.

INTRODUCTION

Numerous scientists have done research for patients with cancer especially for surgical treatment and adjuvant therapy before andpost surgery, trying to find the best therapy to improve patients'life.

Description of the casein chronological order: Post patient admission antibiotics started and the next day a CT needle biopsy performed and a chest drain was inserted. Patient still unwell, worsening become septic and finally patient sent to theatre for operation.

PMH of the patient included: No Allergies DNKA

Operation – **technique:** Right thoracotomy for destroyed right upper lobe in sepsis.

Findings: The upper part of the upper lobe was stack in the thoracic wall with no rib involvement and was excised uncomplicated. Right upper lobectomy was done uneventfully. The upper part of the inferior lobe was excised.

Patient had a good postoperative recovery and discharged home the fifth postoperative day. The pathology report showedpleomorphic carcinoma of the lung. Three weeks post procedure patient developed local recurrence of the carcinoma involving the lower right lobe upper superiorly. Patient was septic again and returned back to theatre. Redo right thoracotomy, no additional lower lobectomy pneumonectomy was decided during the procedure. Finally the tumor was excised from the lower lobe. Patient was discharge the forth postoperative day. Within a week he started Chemotherapy for pleomorphic carcinoma of the lung. Treatment included Carbolatin, Paclitaxel, Ipilimumab and Nivolumab according to study Checkmate Immunotherapy was added also. Patient is asymptomatic and disease free more than two years since initial operation diagnosis.

DISCUSSION

Pulmonary pleomorphic carcinoma is a rare type of lung cancer that comprises 0.1%–0.4% of malignant tumors of the lung. ^{1,2} The incidence of PC has been reported to range from 0.1% to 0.4% of all lung cancers and only a few case reports have been published. ^{1,2}

Is defined as a poorly differentiated NSCLC, such as squamous cell carcinoma, adenocarcinoma.PC of the lung is defined as a poorly differentiated NSCLC, such as squamous cell carcinoma, adenocarcinoma. Also mimicking synchronous pulmonary adenocarcinoma and small bowel sarcoma. 1,3,4In PC, the most common carcinomatous element consists of conventional adenocarcinoma and squamous cell carcinoma and less commonly undifferentiated large cell carcinoma. 1,4Defined as a tumor that combines spindle or giant cell carcinoma with any of the more usual patterns of NSCLC. 1,5,6Considered a variant of other well-known lung cancers because of its biphasic appearance and its frequent association with other histological types.PC is 1 of the 5 subtypes of sarcomatoid carcinoma. 1,2,3,4,5,6 It is easily mixed with the other 4 subtypes of sarcomatoid cancer: spindle cell carcinoma, giant cell carcinoma, carcinosarcoma, and pulmonary blastoma. Because of the limitation of biopsy tissues, pleomorphic carcinoma sometimes cannot be diagnosed precisely before the operation.¹

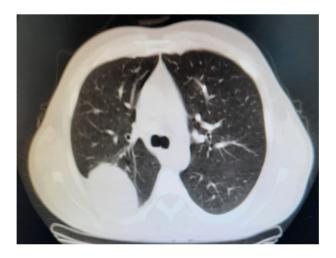

Image 1. CT Scan - pleomorphic carcinoma of the lung

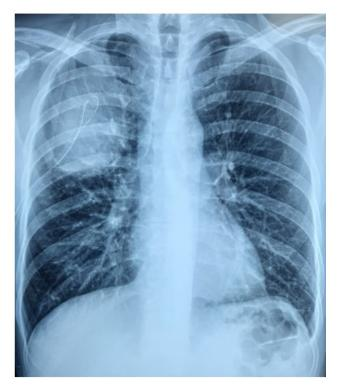

Image 2. CXR Post Drain Insertion

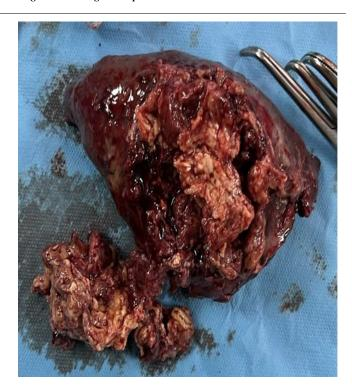

Image 3. Right Upper Lobe

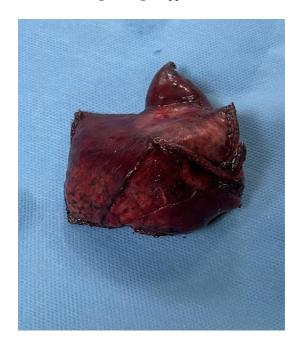

Image 4. Upper part of the inferior right lobe

Common clinical symptoms include irritate cough. hemoptysis, chest pain, and fever. Mean age at diagnosis was 60 to 65 years, and more male patients were found with the gender ratio was about 2.1:1. 60% to 90% of the patients were exsmokers, which suggested a strong correlation with smoking. 1,3,4,5,6,7 Overall, the prognosis for PC is poor. Fishback et al and Rossi et al reported the median survival time is 8 to 19 months. ^{1,5,6}Chang et al ² reported that 7 patients who received surgical resections were found distal metastases within a few months. They occurred in bone and organs, including brain, adrenal gland, esophagus, jejunum, rectum, and kidney.² The advanced pulmonary pleomorphic carcinoma was found to respond poorly to the platinum- and nonplatinum-based chemotherapy regimens.

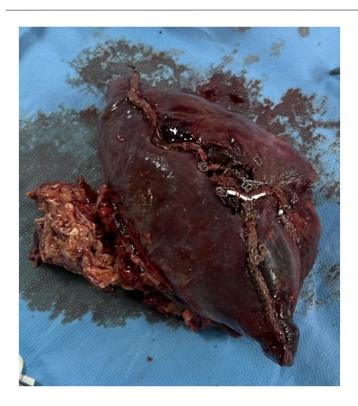

Image 5. Upper part of the inferior right lobe (redo)

All of these are active in NSCLC and conventional radiation therapy has had little effect on PC. 1,10 X Zhang et al presented an interesting case report about an asymptomatic 69 year old female diagnosed by percutaneous lung biopsy with sarcomatoid cancer a mass on the left lingular lobe. Patient underwent left pneumonectomy. The pathological stage was T_{2a}N₀M₀ (Ib). Due to the patient's refusal, adjuvant chemotherapy was not taken and she has been living disease free for 12 months after the surgery. Chang et al² also reported the median survival time was only 3 months for 9 inoperable cases that were treated by chemo radiotherapy. The study patient male 46 year old our patient was symptomatic (fever, cough and WBC= 33.000) decided urgently operation because of sepsis. Patient underwent right upper lobectomy uneventfully. The pathology report showed pleomorphic carcinoma of the lung. Within three weeks patient became septic again and underwent reoperation. Was decided to excised the local recurrence upper part of the right lower lobe and not pneumonectomy. In a week started chemotherapy (included Carbolatin, Paclitaxel, Ipilimumab and Nivolumab according to study Checkmate 9-la), followed by immunotherapy. Patient is well and asymptomatic more than two years post operations. The overall survival rate and disease-free survival rate were 36.6% and 40.7%, respectively, and both rates were significantly lower than for other no small cell lung carcinomas.

CONCLUSION

Pulmonary pleomorphic carcinoma is a rare type of lung cancer that comprises 0.1%–0.4% of malignant tumors of the lung.

Common clinical symptoms include irritate cough, hemoptysis, chest pain, and fever. Mean age at diagnosis was 60 to 65 years, and more male patients were found with the gender ratio was about 2.1:1. 60% to 90% of the patients were exsmokers, which suggested a strong correlation with smoking. Prognosis for PC is poor with median survival time is 8 to 19 months. Protocols and guidelines really help to organize a strategic plan for effective therapy for patients with cancer. Perhaps we should keep in our mind that there not only diseases but also patients who respond differently to therapies.

REFERENCES

- 1. Zhang, X., Wang, Y., Zhao, L., Jing, H., Sang, S., Du. J. 2017. Pulmonary pleomorphic carcinoma. A case report and review of the literature Medicine (Baltimore). Jul 21;96(29):e7465.doi: 10.1097/MD.00000000000007465
- Chang YL, Lee YC, Shih JY, et al. Pulmonary pleomorphic (spindle) cell carcinoma: peculiar clinic pathologic manifestations different from ordinary nonsmall cell carcinoma. Lung Cancer 2001;34:91–7.
- 3. Brambilla E, Travis WD, Colby TV, et al. The new World Health Organization classification of lung tumors. Eur Respir J 2001;18:1059–68.
- 4. Travis WD, Brambilla E, Muller-Hermelink HK, et al. (eds). World Health Organization Classification of Tumors: Pathology and Genetics of Tumors of the Lung, Pleura, Thymus and Heart. Lyon: IARC Press; 2004:53–58.
- 5. Fishback NF, Travis WD, Moran CA, et al.Pleomorphic (spindle/giant cell) carcinoma of the lung.A clinic pathologic correlation of 78 cases. Cancer 1994;73:2936–45.
- 6. Rossi GCA, Sturn N, Migaldi M, et al. Pulmonary carcinomas with pleomorphic, sarcomatoid, or sarcomatous elements: a clinicopathlogic and immunehistochemical study of 75 cases. Am J Surg Pathol 2003;27:11–24.
- 7. Yamamoto S, Hamatake D, Ueno T, et al.Clinicopathological investigation of pulmonary pleomorphic carcinoma. Eur J Cardiothorac Surg 2007;32:873–6.
- 8. Kim TH, Kim SJ, Ryu YH, et al. Pleomorphic carcinoma of lung: comparison of CT features and pathologic findings. Radiology 2004;232:554–9.
- 9. Raveglia F, Mezzetti M, Panigalli T, et al. Personal experience in surgical management of pulmonary pleomorphic carcinoma. Ann Thorac Surg 2004;78:1742–7.
- 10. Bae HM, Min HS, Lee SH, et al. Palliative chemotherapy for pulmonary pleomorphic carcinoma. Lung Cancer 2007;58:112–5.